

Hyperbaric Oxygen Therapy for Non-Healing Wounds

Moshe Kulikovsky MD¹, Tamir Gil MD², Issa Mettanes MD², Ron Karmeli MD³ and Yaron Har-Shai MD²

¹Wound Care Clinic, Linn Medical Center, Clalit Health Services, Haifa and Western Galilee District, Israel

²Plastic Surgery Unit and ³Department of Vascular Surgery, Carmel Medical Center, Haifa, Israel and Rappaport Faculty of Medicine, Technion-Israel Institute of Technology, Haifa, Israel

KEY WORDS: hyperbaric oxygen therapy, transcutaneous oxymetry, non-healing wound, hypoxic wound, problem wound

IMAJ 2009;11:480-485

For Editorial see page 00

Chronic wounds are a significant challenge to the health care system and its professionals. It has been estimated that 1–2% of the population in the industrial world will suffer from leg wounds that might need professional treatment during their lifetime. In 2001, McGuckin et al. [1] estimated that 3 billion dollars a year are expended for the treatment of leg ulcers in the United States. Moreover, this figure does not include the loss of 2 million working days. In 1994 Lazarus and colleagues [2] defined chronic wound as a wound that fails to proceed through an orderly and timely process to produce anatomic and functional integrity, or proceed through the repair process and stages without establishing a sustained anatomic and functional result. Another way to define a chronic wound is by the healing time, i.e., a wound that does not demonstrate a tendency towards healing after 8 weeks of standard wound care. Other terminologies that are used in the literature for the treatment of difficult wounds include: "non-healing wound," "hard to heal wound," "problem wound" and "chronic cutaneous ulcer."

The treatment approach to non-healing wounds is based on three principles: a) treating the main etiology, b) locating and removing the delaying factors, and c) providing the optimal environment for wound healing. Local wound treatment includes: cleansing and debridement, modern wound dressing, and innovative treatments for wound healing – such as negative pressure wound treatment, topical growth factors, cultured skin, and macrophages.

Oxygen is an essential component of wound healing, and the rate of healing can be directly linked to the level of tissue oxygenation. According to Mogford and Mustoe [3],

wound ischemia is, arguably, the most common cause of wound-healing failure. Hyperbaric oxygen therapy is a treatment for hypoxic wounds. It utilizes oxygen as a drug and the hyperbaric chamber as the mechanical tool for elevating its concentration at the target area. During the treatment, the patient breathes 100% of oxygen, while the surrounding atmospheric pressure is higher than at sea level.

This review article elaborates on the history of HBOT, the rationale of the physiological treatment, clinical indication and contraindications, patient selection, treatment protocols and side effects.

HISTORICAL BACKGROUND

The first hyperbaric chamber was constructed in London in 1662 by Henshaw [4] and was termed "Domicilium." This chamber compressed room air for treating numerous illnesses such as inflammation, scurvy, arthritis and rickets, but most likely the compression pressure was too low to induce any physiological effect. Following the discovery of oxygen in the late 1700s by Priestley [5], the development of a pneumatic laboratory enriched with oxygen for the treatment of chronic conditions such as leprosy was established by Beddoes. In 1887 hyperbaric oxygen was first recommended by Valenzuela for the treatment of bacterial infections [6]. The popularity of HBOT was significantly enhanced during the Spanish flu epidemic in 1918, and later as a result of the increased interest in underwater military activities which promoted its use for diving and decompression sickness.

The golden age of HBOT began in the late 1950s following the scientific publication by Boerema [7], "Life without blood," in which it was demonstrated that unanesthetized pigs behaved normally with an average hemoglobin of 0.45 g/dl while breathing 100% oxygen in a pressurized chamber of 3 atmosphere absolute. Since the 1970s, more scientifically sound guidelines for the use of HBOT have been formulated, based on prospective randomized controlled clinical trials

HBOT = hyperbaric oxygen therapy

and well-executed basic science studies. The benefits of hyperbaric medicine were subsequently observed for split-thickness skin graft take, flap survival and salvage, acute thermal burns, necrotizing fasciitis infections, chronic wound healing including diabetic ulcers (if adequate vascular inflow is present), hypoxic wounds and radiation injuries.

RATIONALE FOR HBOT FOR NON-HEALING WOUNDS

THE HYPOXIC DAMAGE

Oxygen is essential for intracellular aerobic metabolism. Ischemia/tissue hypoxia (oxygen levels below 30 mmHg) impairs significantly normal metabolic activity and wound healing [8]. Anaerobic metabolism provides insufficient energy for the hypoxic wound [9]. Oxygen is necessary for fibroblast proliferation [10], collagen synthesis, exportation of collagen from the fibroblast cell membrane [11] and neoeithelialization [12].

The extent of wound repair is related to the tissue oxygen concentration [13]. Angiogenesis at the wound's edges is driven by the existing oxygen gradient [14]; the center of the wound has poor oxygenation, whereas the periphery is oxygen rich. This gradient drives macrophages to produce angiogenesis factors until the blood vessel growth towards the wound center is complete. Better oxygen delivery to the wound causes a steep oxygen gradient from the wound edges toward the hypoxic wound center (which is also rich in lactic acid) and subsequently promotes wound repair [15]. Moreover, hypoxia impairs resistance to infection. Bacterial load is higher in hypoxic tissue when compared with hyperoxic tissue [16] since the ability of leukocytes to resist infection is oxygen gradient dependent [17]. High oxygen concentration enhances the ability of leukocytes to produce free radicals, thus causing bacterial death.

THE PHYSIOLOGY OF HYPERBARIC OXYGEN THERAPY

Hyperbaric oxygen therapy involves inhalation of 100% oxygen at a pressure of usually 1.9–2.5 ATA. This therapy results in tissue oxygen levels that are 10 times higher than the usual levels [10]. An intact or only limited damaged regional vascular supply is a prerequisite for oxygen to reach ischemic tissues. The total oxygen content of blood is equal to the hemoglobin-carrying capacity together with the dissolved oxygen content. Under normal conditions 98% of oxygen is bound to hemoglobin and carried in the bloodstream, while the remaining 2% is dissolved in the plasma.

According to Henry's law (increased solubility of gases in liquid opposed to partial pressure), the increase in the atmo-

spheric pressure magnifies the amount of dissolved oxygen in blood plasma. Breathing 100% oxygen under hyperbaric conditions elevates the arterial pO₂ from approximately 100 mmHg, at 1 ATA sea level) to around 1500 mmHg at 2 ATA and up to 2000 mmHg at 3 ATA [8]. The latter is sufficient to supply the tissue with all the metabolic requirements even in the absence of hemoglobin. The dissolved plasma oxygen passes even through partially occluded capillaries, where the passage of red blood cells is limited [18]. The dissolved oxygen content remains at its elevated levels for 2 to 4 hours after HBOT has been terminated [19], which induces the synthesis of endothelial cell nitric oxide synthase. Furthermore, according to Krogh's model [20], when the arterial pO₂ is 2000 mmHg (accomplished by breathing 100% oxygen at 3 ATA) the diffusion distance of oxygen increases fourfold.

Other mechanisms by which HBOT promotes oxygen delivery and wound healing include improved red blood cell deformability and flow, reduction of edema and induction of angiogenesis [21].

Beyond the most superficial cell layers, there is no significant topical oxygen diffusion. Thus, delivering additional oxygen to hypoxic tissue must be done systemically, under hyperbaric conditions [22] and not as advocated by others, namely, using topical oxygen therapy.

In hypoxic wounds an appropriate vascular evaluation and treatment is a prerequisite prior to HBOT

CLINICAL EVIDENCE SUPPORTING HBOT TO TREAT NON-HEALING WOUNDS

The value of hyperbaric oxygenation has been well established in the treatment of hypoxic and ischemic wounds. Several randomized controlled clinical trials [23-27] have demonstrated that HBOT is an effective adjunct treatment for diabetic ischemic foot ulcers and has significantly reduced the incidence of leg amputations. A Cochrane Database Systemic Review [28] concluded that in diabetic patients with foot ulcers, HBOT significantly reduced the risk of major amputation and may improve healing after 1 year. Furthermore, in Canada, adjunctive HBOT for diabetic foot ulcers was found to be cost-effective compared with standard care [29].

The Undersea and Hyperbaric Medical Society and the European Undersea and Baromedical Society indicated that HBOT is an adjunctive treatment for hypoxic non-healing wounds. Medical insurance companies such as The BlueCross/BlueShield and the Agency for Healthcare Research and Quality concluded that there is sufficient evidence to support the adjunctive use of HBO, following revascularization, in the treatment of adequately perfused chronic non-healing-wounds of the lower extremity [30]. The Jury of the Joint Conference on Oxygen and Tissue Repair, established by

ATA = atmosphere absolute

Figure 1. Algorithm: HBOT for patient with non-healing wound



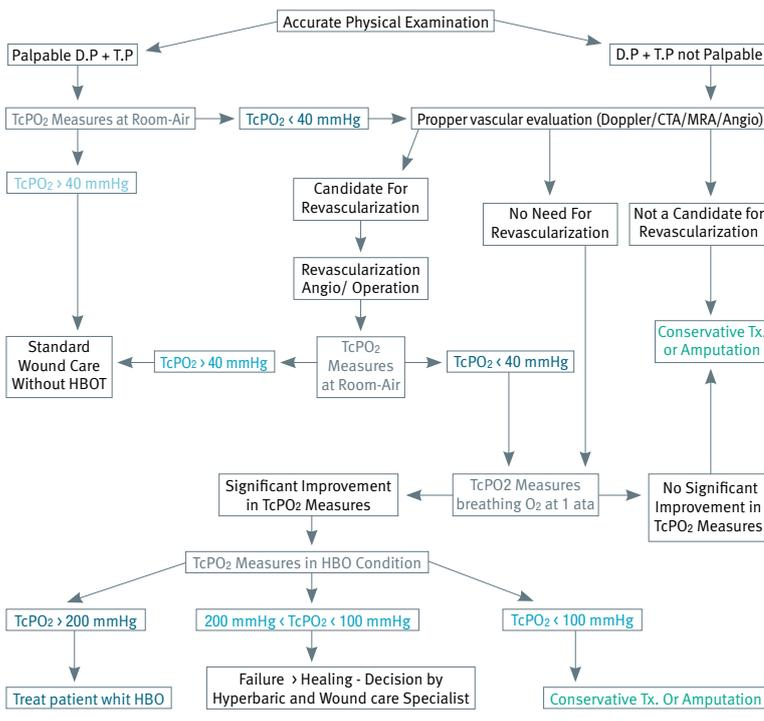

the European Committee for Hyperbaric Medicine and the European Tissue Repair Society, recommended in October 2006 [31] that "HBO can be used when standard care fails to achieve oxygen levels necessary for normal wound healing." Furthermore, it was concluded, "Presently there is reliable evidence that HBO is effective in reducing major amputations in patients with diabetic foot ulcers."

PATIENT SELECTION FOR HBOT

Patients who will benefit from HBOT as adjuvant treatment for non-healing wounds are those who suffer from hypoxic wound with significant improvement of the hypoxia during oxygen breathing at hyperbaric conditions. In order to assess the wound perfusion and oxygenation, an objective method is provided: transcutaneous oxygen pressure. This simple, reliable and non-invasive diagnostic tool can be used for the assessment of tissue perfusion in the vicinity of the non-healing wound. In addition, TcPO₂ may be used for the assessment of wound-healing potential, patient selection for HBOT, and in some institutions is used for selection of the amputation level.

Transcutaneous oxymetry is the recommended method for patients with hypoxic wounds who will benefit mostly from adjunctive HBOT

TcPO₂ -= transcutaneous oxymetry

Two main questions regarding TcPO₂ measurements should be addressed before administering HBOT for non-healing wounds: Is the wound hypoxic, and does the hypoxia improve significantly during HBOT? In answer to the first question, a measurement of TcPO₂ lower than 35 mmHg in room air is indicative of tissue hypoxia. Regarding the second question, a measurement of in-chamber TcPO₂ of 200 mmHg or more is indicative of a successful HBOT [30]. In rare cases a paradoxical TcPO₂ response occurs as a result of severe vasoconstriction, i.e., reduced TcPO₂ measurements under hyperbaric conditions. Figure 1 represents an algorithm for hyperbaric oxygen therapy for chronic wounds.

TREATMENT PROTOCOLS

Hyperbaric oxygen treatments for hypoxic wound healing are usually delivered at 1.9–2.5 ATA for sessions of 90–120 minutes each. During the treatment the patient breathes 100% oxygen. A few studies in the literature suggest that higher treatment pressure may not always raise a higher tissue pO₂, probably due to large vessel vasoconstriction as a reaction to hyperoxia.

Treatments are given once a day five to six times a week as an adjunct to appropriate surgical, medical and topical treatment. Treatments can be continued until the achievement of 100% granulation tissue in the wound bed. The average number of treatments is 35 [30], although clinical evidence of wound improvement should be demonstrated after 15–20 treatments [32]. Therefore, the non-healing wound should be reassessed continuously during the entire HBOT regimen by a trained hyperbaric physician together with a wound care specialist.

SIDE EFFECTS

Most side effects of HBOT are mild, and with good nursing are rare; however, more severe side effects should be considered. There are two categories of side effects:

• **CAUSED BY ATMOSPHERIC PRESSURE CHANGES**

The most frequent side effect is middle ear barotraumas, which is expressed in its mild case as hyperemia of the ear drum, demonstrated by painful bulging and accompanied by bleeding to the middle ear in severe cases. Ear drum perforation might also occur. A rare but serious side effect is

perilymph leak from the inner ear into the middle ear due to perforation of the oval window [33]. The most serious barotrauma side effect, which is very rare, is lung related, namely, pneumothorax and tension pneumothorax. Only a

few reports have been published, all of which were related to ventilated or comatose patients receiving HBOT [34].

• **CAUSED BY THE RISE IN OXYGEN PARTIAL PRESSURE**

Brain oxygen toxicity was first described by Bert in 1878 [35]. The clinical manifestations are convulsions resembling grand mal seizures, which resolve completely without any neurological deficits after removal of the oxygen mask [36]. Brain oxygen toxicity is pressure dependent and the threshold for immediate toxicity is reached by breathing 100% oxygen at 3.0 ATA. At lower partial pressures, the threshold is time dependent. To avoid oxygen toxicity, planned intervals are utilized during the hyperbaric treatment for air breathing [37]. The incidence of oxygen brain toxicity is estimated at between one and three cases for 10,000 treatments. These differences are most likely attributed to the range of different treatment protocols in various HBOT facilities.

Oxygen lung toxicity is due to the cumulative damage from oxygen free radicals to lung parenchyma and airways, which is manifested as tracheobronchitis in mild cases and might develop in severe cases to full-blown respiratory distress syndrome. Lung toxicity is time dependent and may occur only in prolonged hyperbaric treatments, which is not the case in the profiles of HBOT for non-healing wounds.

Transient myopia may occur following 40 repetitive HBOT sessions, but is reversed a few weeks after the cessation of treatment.

CONTRAINDICATIONS

There are only a few absolute contraindications for HBOT. The most important is uncontrolled pneumothorax, since it might deteriorate to tension pneumothorax under pressure changes. Other absolute contraindications are current or recent treatment with adriamycin, bleomycin or doxorubicin. The concern is that HBOT may aggravate the cardiac and pulmonary toxicity, but this concern is based on animal studies only. Another contraindication is treatment with disulfiram since it increases the risk of developing oxygen toxicity. Since most of the contraindications are relative, HBOT benefits should be considered versus the risks. Relative contraindications include respiratory infection (might cause sinus and middle ear barotraumas), severe asthma/chronic obstructive pulmonary disease (might cause pneumothorax), high fever (might aggravate the risk of oxygen toxicity), and steroid treatment (aggravates the risk for oxygen toxicity). Other relative contraindications are seizure disorders, pregnancy, not approved implanted pacemaker, history of optic neuritis, and claustrophobia.

Malignancy and even active malignancy is not a contraindication. Moreover, some studies have demonstrated the superiority of HBOT combined with radiotherapy for

Figure 2. Monoplace chamber (with permission of Haux-Life-Support™)



Figure 3. Multiplace chamber (with permission of Haux-Life-Support™)



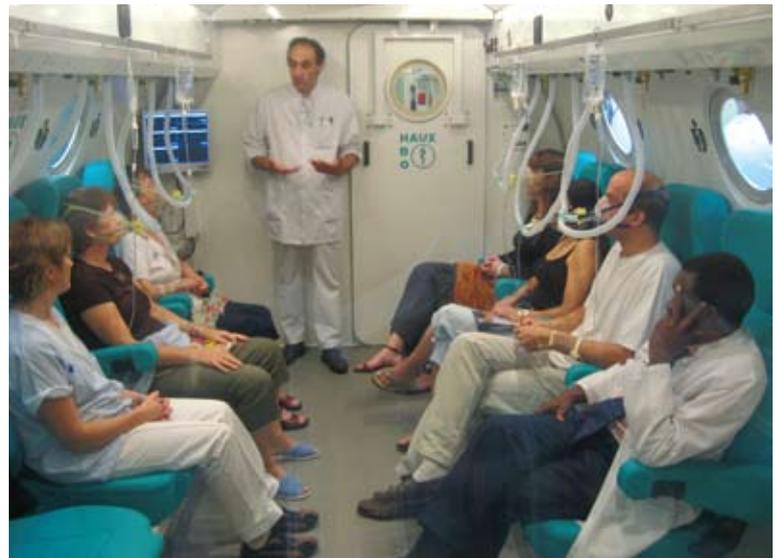

shrinking tumors [38]. However, it should be kept in mind that skin tumors or skin metastasis may be the cause of non-healing. Therefore, if malignancy in a non-healing wound is suspected, a histopathological biopsy should be taken.

MONOPLACE VERSUS MULTIPLACE CHAMBER

The hyperbaric chamber is the vehicle that enables the hyperbaric condition and there are two types. The monoplace is for a single supine patient [Figure 2]; the chamber is compressed with oxygen and the patient breathes the compressed oxygen from the environment. The multiplace is designed for several patients seated or supine [Figure 3]; the chamber is compressed with air and the patient breathes the compressed oxygen from a

Table 1. Monoplace vs. multiplace

	Multiplace	Monoplace
Advantages	<ul style="list-style-type: none"> • Comfortable • All patients (including unstable and intubated) • Different treatments tables and pressures • Medical personnel inside the chamber (to help patient if necessary) 	<ul style="list-style-type: none"> • Cost and cost-effectiveness • Mobile • No need for mask or hood • One-person operation
Disadvantages	<ul style="list-style-type: none"> • Cost and cost-effectiveness • Large crew needed to operate the machine • Not mobile • Medical personnel inside the chamber (risk of decompression) 	<ul style="list-style-type: none"> • Only stable and conscious patients • Pressure limited • Enriched oxygen environment

mask or hood. Most multiplace chambers have more than one compartment that serve as an entry lock for personnel to lock in and out of the chamber. The advantages and disadvantages of the two hyperbaric chambers are summarized in Table 1.

CONCLUSIONS

Hyperbaric oxygen is a well-accepted adjuvant treatment for hypoxic wounds and is recommended by different medical societies, health organizations and healthcare agencies. Patient selection for HBOT should be executed carefully and according to accepted guidelines. HBOT should be considered in cases of hypoxic wound (due to ischemia) that demonstrate reversibility of tissue hypoxia under hyperbaric oxygen conditions. Hypoxia and responsiveness to oxygen is measured by TcPO₂. The best predictive measure to evaluate the benefit from HBOT for wound healing is TcPO₂ values above 200 mmHg in hyperbaric oxygen conditions. HBOT is not indicated for non-hypoxic wounds. Wound caregivers should always keep in mind that HBOT is only an adjuvant treatment. A multidisciplinary approach and optimal topical wound treatment are the cornerstones of wound therapy.

Correspondence:

Dr. M. Kulikovskiy
 Wound Care Clinic, Linn Medical Center, Haifa 35152, Israel
Phone: (972-4) 856-8340
Fax: (972-4) 856-8441
email: kmosh@bezeqint.net

References

1. McGuckin M, Waterman R, Brooks J, et al. Validation of venous leg ulcer guidelines in the United States and United Kingdom. *Am J Surg* 2002; 183: 132-7.
2. Lazarus GS, Cooper DM, Knighton DR, et al. Definitions and guidelines for assessment of wounds and evaluation of healing. *Arch Dermatol* 1994; 130: 489-93.
3. Mogford JE, Mustoe TA. Experimental models for wound healing. In: Falanga V, ed. *Cutaneous Wound Healing*. London: Martin Dunitz Ltd, 2001: 109-22.
4. Henshaw N. *A Register for the Air; in Five Chapters*. Dublin, 1664.
5. Priestly J (1775) . The Discovery of Oxygen, Part I. In: Faulconer A, Keys TC, eds. *Foundation of Anesthesiology*, Vol 1. Springfield: Thomas, 1965: 39-70.

6. Irvin T, Smith G. Treatment of bacterial infections with HBO. *Surgery* 1968; 63: 363.
7. Boerema I, Meyne NG, Brummelkamp WH. Life without blood. A study of the influence of high atmospheric pressure and hypothermia on dilution of the blood. *J Cardiovasc Surg*. 1960 ; 1: 133-46
8. Hunt TK, Twomey P, Zederfeldt B, Dunphy JE. Respiratory gas tensions and pH in healing wounds. *Am J Surg* 1967; 114(2): 302-7.
9. LaVan FB, Hunt TK. Oxygen and wound healing. *Clin Plast Surg* 1990; 17(3): 463-72.
10. Niinikoski J. Effect of oxygen supply on wound healing and formation of experimental granulation tissue. *Acta Physiol Scand Suppl* 1969; 334: 1-72.
11. Hunt TK, Pai MP. The effect of varying ambient oxygen tensions on wound metabolism and collagen synthesis. *Surg Gynecol Obstet* 1972; 135: 561-7.
12. Pai MP, Hunt TK. Effect of varying oxygen tension on healing in open wounds. *Surg Gynecol Obstet* 1972; 135(5): 756-8.
13. Shandall A, Lowndes R, Young HL. Colonic anastomotic healing and oxygen tension. *Br J Surg* 1985; 72(8): 606-9.
14. Knighton DR, Silver IA, Hunt TK, et al. Regulation of wound-healing angiogenesis – effect of oxygen gradients and inspired oxygen concentration. *Surgery* 1981; 90: 262-70.
15. Silver IA. Cellular microenvironment in healing and non-healing wounds. In: Hunt TK, Heppensstall RB, Pines E, Rovee D, eds. *Soft and Hard Tissue Repair*. New York: Prager, 1984: 50-66.
16. Hunt TK, Linsey M, Grislis H, Sonne M, Jawetz E. The effect of differing ambient oxygen tensions on wound infection. *Ann Surg* 1975; 181(1): 35-9.
17. Hohn DC, Mackay RD, Halliday B, et al. The effect of oxygen tension on the microbicidal function of leukocytes in wounds and in vitro. *Surg Forum* 1976; 27: 18-20.
18. Biglow WG. The microcirculation. *Can J Surg* 1964; 7: 237-9.
19. Boykin JV. Hyperbaric oxygen therapy: a physiological approach to selected problem wound healing. *Wounds* 1996; 8(6): 183-98.
20. Krogh A. The number and distribution of capillaries in muscle with calculations of the oxygen pressure head necessary for supplying the tissue. *J Physiol* 1919; 52(4): 409-15.
21. Marx RE, Ehler WS, Tayapongsak P, Pierce LW. Relation of oxygen dose to angiogenesis. Induction in irradiated tissue. *Am J Surg* 1990; 160: 519-14.
22. Niinikoski J. Physiologic effects of hyperbaric oxygen on wound healing processes. In: Mathieu D, ed. *Handbook of Hyperbaric Medicine*. Dordrecht, The Netherlands: Springer, 2006: 135-45.
23. Baroni G, Porro T, Faglia E, et al. Hyperbaric oxygen in diabetic gangrene treatment. *Diabetes Care* 1987; 10: 81-6.
24. Faglia E, Favale F, Aldeghi A, et al. Adjunctive systemic hyperbaric oxygen therapy in treatment of severe prevalently ischemic diabetic foot ulcer; a randomized study. *Diabetes Care* 1996; 19(12): 1330-43.
25. Doctor N, Pandya S, Supe A. Hyperbaric oxygen therapy in diabetic foot. *J Postgrad Med* 1992; 38(3): 112-14.
26. Abidia A, Kuhan G, Laden G, et al. Hyperbaric oxygen therapy for diabetic leg ulcers – a double blind randomized controlled trial. *Undersea Hyperbar Med* 2001; 28(Suppl): 64 (Abstract).
27. Kalani M, Jornekog G, Naderi N, Lind F, Brismar K. Hyperbaric oxygen therapy (HBO) in treatment of diabetic foot ulcer long-term follow-up. *J Diabetes Complic* 2002; 16: 153-8.
28. Kranke P, Bennett M, Roeckl-Wiedmann I, Debus S. Hyperbaric oxygen therapy for chronic wounds. *Cochrane Database Syst Rev* 2004; (2): CD004123.
29. Chuck AW, Hailey D, Jacobs P, Perry DC. Cost-effectiveness and budget impact of adjunctive hyperbaric oxygen therapy for diabetic foot ulcers. *Int J Technol Assess Health Care* 2008; 24(2): 178-83.
30. Fife C. Hyperbaric oxygen therapy applications in wound care. In: Sheffield P, Smith A, Fife C, eds. *Wound Care Practice*. Flagstaff, AZ: Best Publishing Company, 2004: 661-84.
31. Niinikoski J, Bakker D, Cronje F, et al. ECHM-ETRS joint conference on oxygen and tissue repair, Ravenna, Italy, 27-28 October, 2006: Recommendations by the international jury. *Int J Low Extrem Wounds* 2007; 6(3): 139-42.

-
32. Otto GH, Buyukcakir C, Fife C. Effects of smoking on cost and duration of hyperbaric oxygen therapy for diabetic patients with non-healing wounds. *Undersea Hyperbar Med* 2000; 27: 67-123.
33. Edmonds C, Freeman P, Tokin J. Fistula of the round window in diving. *Acad Ophthalmol Otolaryngol* 1974; 78: 444-7.
34. Kulikovsky M, Otto GH, Smith L, et al. Routine pulmonary function tests prior to hyperbaric oxygen therapy are not indicated. Proceedings, Undersea and Hyperbaric Medical Society Annual Meeting, June 2000, Norway. *Undersea Hyperbar Med* 2000; 27(Suppl): 31 (Abstract).
35. Bert P. Barometric Pressure: Research in Experimental Physiology, Paris 1878. Trans by Hitchcock MA, Hitchcock FA. Columbus, Ohio: College Book CO.
36. Bitterman H. Oxygen: an anti-inflammatory drug. *Isr Med Assoc J* 2007; 9: 874-6.
37. Bitterman N, Bitterman H. Oxygen toxicity. In: Mathieu D, ed. Handbook of Hyperbaric Medicine. New York: Springer, 2006: 731-66.
38. Al-Walili NS, Butler GJ, Beale J, Hamilton RW, Lee BY, Lucas P. Hyperbaric oxygen and malignancies: a potential role in radiotherapy, chemotherapy, tumor surgery and phototherapy. *Med Sci Monit* 2005; 11(9): 279-89.